

Fig. 1

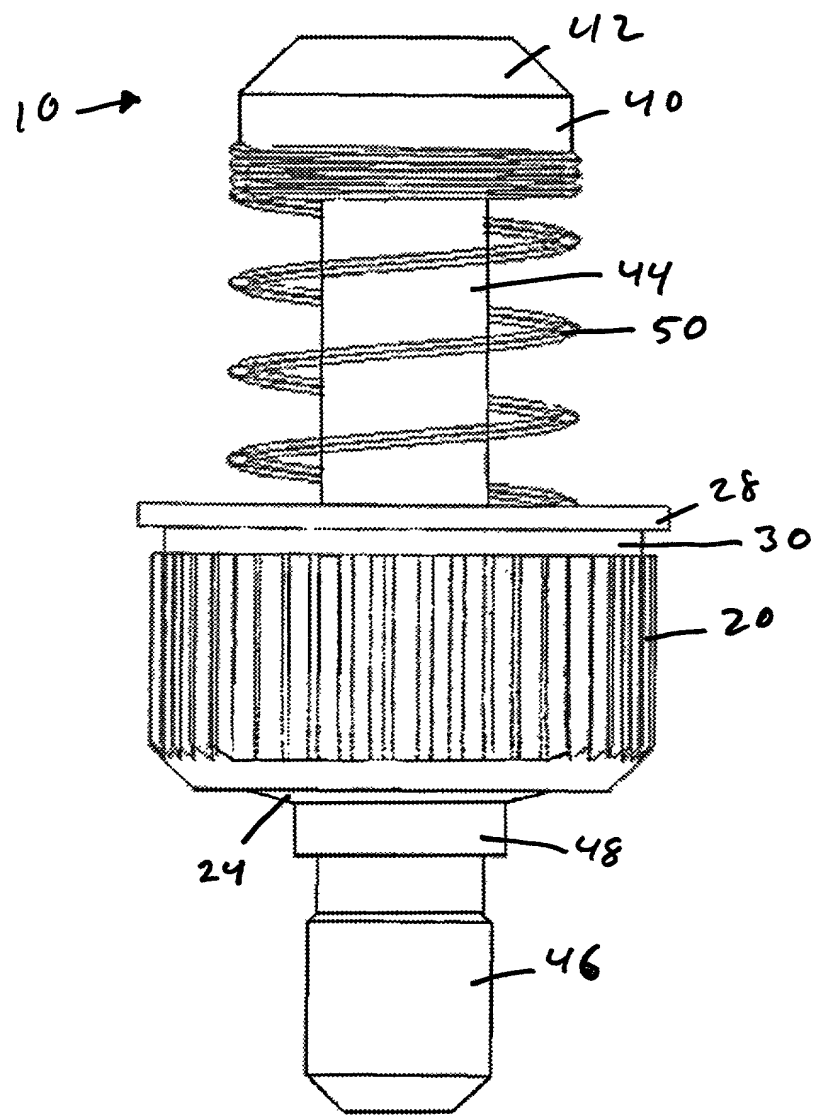

Fig. 4

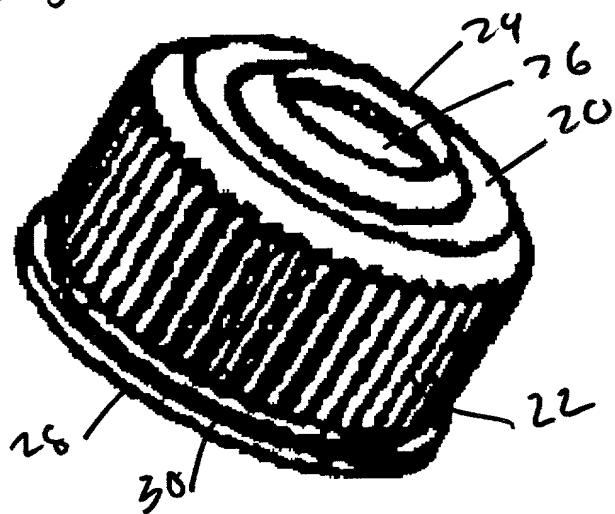

Fig. 5

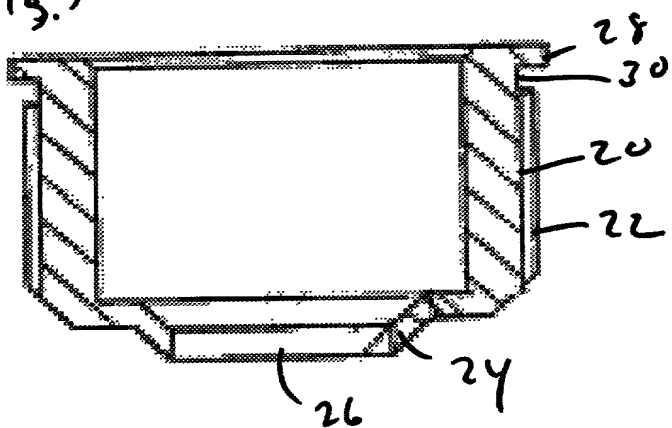

Fig. 6

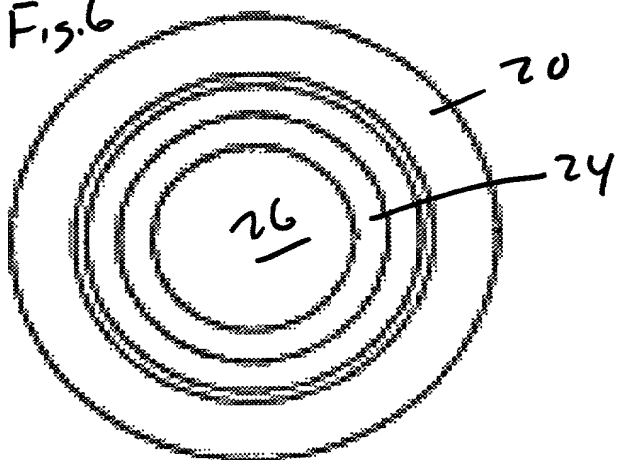

Fig. 2



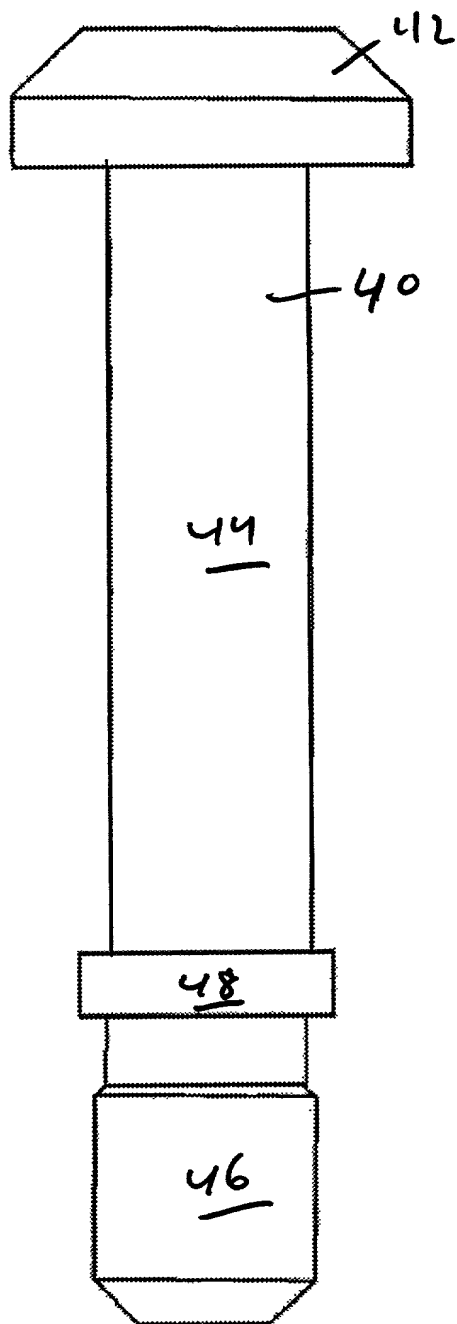

Case	Age	Sex	Occupation	Duration of illness	Site of lesion	Pathological changes	Microscopic findings	Diagnosis
1	45	M	Farmer	10 years	Brain	Chronic	Microscopic	Alzheimer's disease
2	65	F	Housewife	5 years	Brain	Chronic	Microscopic	Alzheimer's disease
3	75	M	Teacher	15 years	Brain	Chronic	Microscopic	Alzheimer's disease
4	85	F	Retired	20 years	Brain	Chronic	Microscopic	Alzheimer's disease
5	95	M	Retired	25 years	Brain	Chronic	Microscopic	Alzheimer's disease

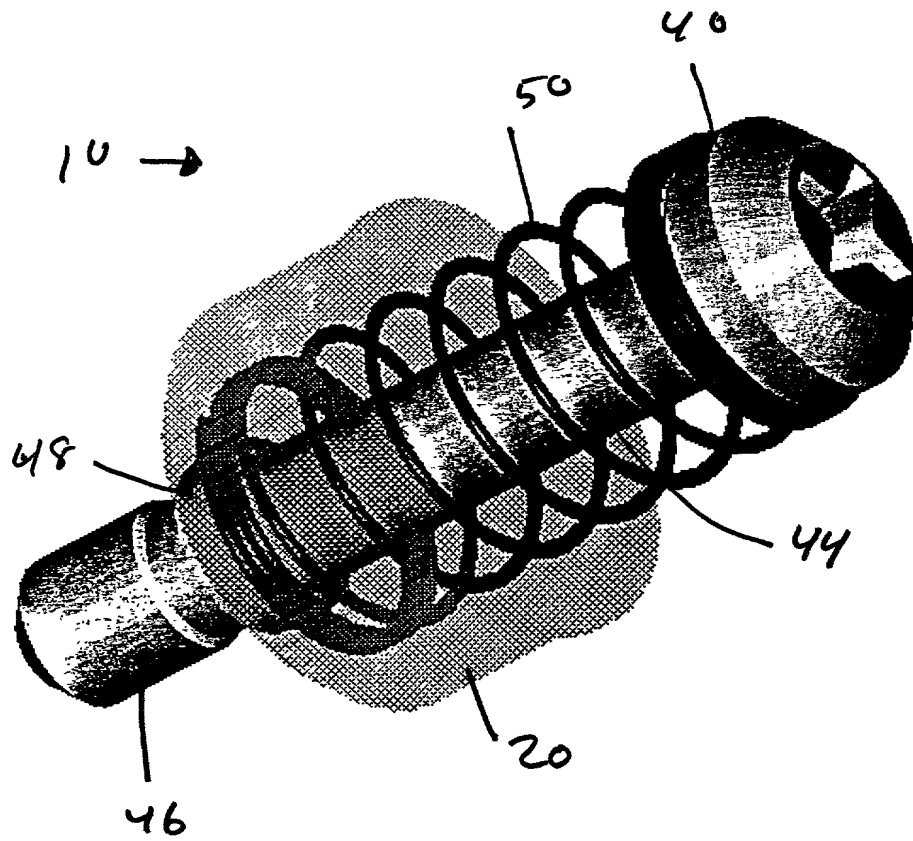

Fig. 7

